

# Veterinary and Comparative Biomedical Research

## CASE REPORT

### Surgical Removal of a Third (Cutaneous) Horn in a Ram: A Case Report

Alireza Shaikhzadeh <sup>1\*</sup> , Amin Bigham Sadegh <sup>1</sup> 

<sup>1</sup> Department of Clinical Sciences, Faculty of Veterinary Medicine, Shiraz University, Shiraz, Iran

Online ISSN: 3060-7663

[https://doi.org/ 10.22103/vcbr.2025.24880.1048](https://doi.org/10.22103/vcbr.2025.24880.1048)

#### \*Correspondence

Author's Email:

[Alirezashaikhzadeh@shirazu.ac.ir](mailto:Alirezashaikhzadeh@shirazu.ac.ir)

#### Article History

Received: 5 February 2025

Revised: 13 March 2025

Accepted: 11 April 2025

Published: 24 April 2025

#### Keywords

Cutaneous Horn  
Ram  
Surgery

#### Running Title

Third Horn Removal in Ram

#### Abstract

Cutaneous horn, also known as *Cornu cutaneum*, is a firm, hyperkeratotic, cone-shaped projection from the skin surface that varies in size. These keratinous skin lesions may be classified as primary benign, premalignant, or malignant. The etiology of *Cornu cutaneum* remains unclear; however, it is believed to be associated with exposure to radiation, certain tumors, and various viruses. A 2-year-old ram, weighing 60 kilograms, was admitted to Shiraz University Teaching Hospital with a primary complaint of ram fighting and horn fracture. A thorough examination of the case revealed that the ram had three horns, with the third horn (cutaneous horn) exhibiting a fracture. The cutaneous horn was located on the nose, and upon inspection, it was observed to be movable and lacked a root. The consistency of the cutaneous horn was found to be comparable to that of primary horns. The present study reports a case of third (cutaneous) horn of a ram treated with surgical excision, and the rationale for this intervention is discussed. A surgical excision was performed, and an elliptical incision was made, taking into consideration the cutaneous limitations for surgical wound closure. Postoperative care involved surgical wound closure, and the ram was discharged approximately two hours later. Unfortunately, a histopathological examination of the lesion was not possible. However, its location and the absence of any evidence of malignancy suggest a potential association with sun exposure.

**How to cite this article:** Alireza Shaikhzadeh, Amin Bigham Sadegh. Surgical Removal of a Third (Cutaneous) Horn in a Ram: A Case Report. *Veterinary and Comparative Biomedical Research*, 2025, 2(2): 1 – 5. <http://doi:10.22103/vcbr.2025.24880.1048>



© The Author(s), 2025. This open-access article is licensed under a Creative Commons Attribution-NonCommercial 4.0 International License (CC BY-NC 4.0), permitting non-commercial use, distribution, and reproduction in any medium, provided the original author(s) and source are properly credited. No commercial use or modifications are allowed without prior permission. Third-party material is included under the same license unless otherwise stated. To view a copy of this license, visit <http://creativecommons.org/licenses/by-nc/4.0/>.

## Introduction

The majority of bovids, including cattle, buffalo, goats, sheep, and ibex, are characterized by the presence of a pair of sharp, curved horns on their heads. It is noteworthy that these horns do not undergo annual shedding; rather, they undergo continuous growth due to the proliferation of germinal cell layer (1). The functions of horns are diverse and include mate attraction, thermoregulation, defense against predators, and intraspecific combat (2, 3). Horns have evolved into diverse shapes over the course of millions of years (4). Concurrently, the primary constituent of horns, keratin, has remained unchanged. Keratin is a structural protein produced by keratinocytes (5, 6). The shape of horns in different species corresponds to their specific fighting behaviors (4, 7). Furthermore, it should be noted that the microstructures and mechanical properties of horns may be associated with their fighting behaviors (8, 9). Cutaneous

horn, otherwise known as *Cornu cutaneum*, is a firm, hyperkeratotic, and cone-shaped projection from the skin surface that varies in size (10). These keratinous skin lesions may be classified as primary benign, premalignant, or malignant (11, 12). The primary cause of *Cornu cutaneum* is not yet fully understood, but it is believed to be associated with exposure to radiation, certain tumors, and various viruses (12, 13). Regions of the body with increased exposure to radiation, such as the scalp, nose, eyelid, neck, and the cartilaginous portion of the ear, are more susceptible to this condition (14). While there are limited reports of cutaneous horn in animals compared to humans, these lesions have been documented in cattle, sheep, goats, birds, horses, pigs, dogs, and cats, as well as in wild animals (12, 15). The present study reports a case of third (cutaneous) horn in a ram treated with surgical excision.



**Figure 1.** Clinical view of third (cutaneous) horn and its fracture

## Case Presentation

### History

A 2-year-old ram, weighing 60 kilograms, was admitted to Shiraz University Teaching Hospital with the primary complaint of ram fighting and horn fracture. A thorough examination of the case revealed that the ram had three horns: the broken horn was the third and additional horn (cutaneous horn). This additional horn was located on the nose, and no bleeding was observed at the fracture site

(Figure 1). Additionally, no signs of infection or miasis were detected. The owner reported that the ram had developed a third horn at approximately three months of age, which was subsequently removed once but regrown later.

### Clinical and Laboratory Findings

A general physical examination revealed that the animal exhibited signs of discomfort, as evidenced by a lack of appetite. The animal was not febrile. A rectal temperature of 39°C and a heart rate of 83 beats per minute were

recorded. During inspection, the intact parts of the horn were found to be mobile and lacked a root. The consistency of the cutaneous horn was found to be identical to that of the primary horns. No other abnormalities were observed. A blood specimen was obtained for serological analysis to detect brucellosis, and the test results were negative.

### Surgical Treatment

Given the presence of a fractured horn, resulting pain, and the owner's desire to preserve the ram, surgical excision was deemed necessary (Figure 2).



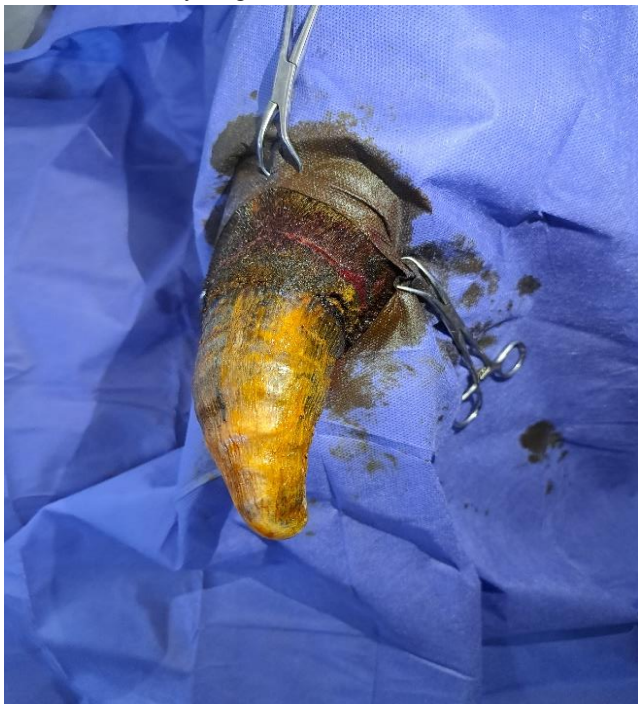

**Figure 2.** Prepared skin and horn for excision and elliptical incision

Due to the location of the cutaneous horn and specific considerations for ruminant anesthesia, it was decided that sedation and local anesthesia would be the best approach for the surgery. Sedation was achieved by injecting 10 mg/2 ml of diazepam into the jugular vein. Local anesthesia was administered by injecting lidocaine 2% in an inverted "V" shape and around the base of the horn. Vital signs, such as heart rate, respiration rate, and temperature, were carefully monitored throughout the procedure. The surgical site (around the cutaneous horn) was shaved and prepared by scrubbing with povidone iodine solution three times. An elliptical incision was made, considering the cutaneous limitations for wound closure. It was observed that the horn had no connection to the sinuses or nasal cavity. The horn was excised by undermining as it lacked a bony root. The underlying tissues were dense and fibrotic (Figure 3). After excision, the wound edges did not come together, requiring undermining to create a sufficient

margin for suturing. The underlying tissues were sutured with vicryl No. 2 using a simple continuous pattern, followed by skin suturing with silk No. 2 using a tension-relieving pattern (Figure 4). Postoperative care included administering antibiotics (penicillin-streptomycin 3+3, 15000 IU/kg intramuscular injection once daily for 4 days) and analgesics (ketoprofen 3 mg/kg intramuscular injection once daily for 4 days). Following a four-day postoperative period and a subsequent 14-day follow-up, the patient demonstrated a full recovery, with no adverse complications observed.



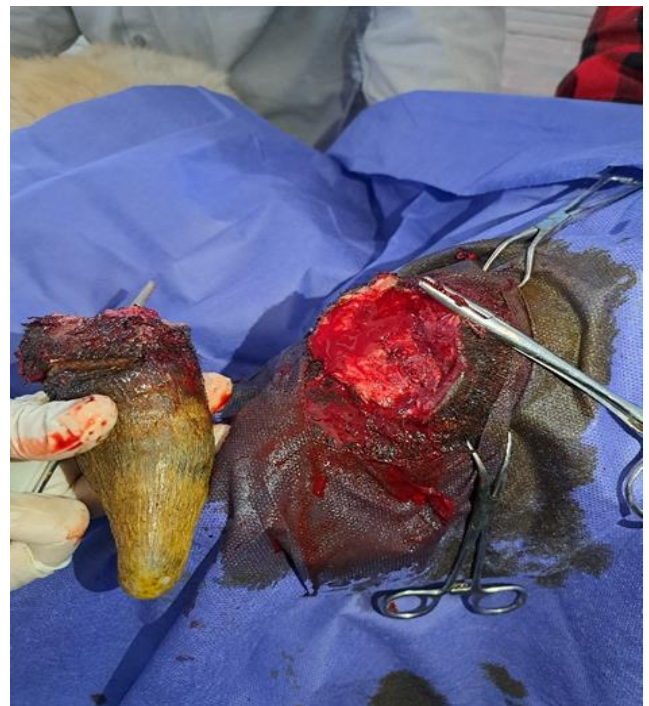

**Figure 3.** Third (cutaneous) horn after excision

### Discussion

Cutaneous horn, *Cornu cutaneum*, is an uncommon, conical, dense, and hyperkeratotic lesion that may be triggered by a variety of factors. While 60% of these cases are benign, there are also premalignant and malignant causes. The body parts involved are often related to burns, actinic and sun exposure (16, 17). In this particular case, the cutaneous horn was located on the nose, a region of the body frequently exposed to the sun. This observation suggests a potential correlation between the development of cutaneous horn and sun exposure. Despite the absence of a specific etiology for cutaneous horn in some reports, as evidenced by the case of a cutaneous horn on the pinna of a goat (18), other reports have associated these projections with tumors. One such report indicates that a horn-like mass located on the pinna of a sheep is attributable to trichoblastoma, arising from hair follicles or associated glands (13). Another report has associated the cutaneous horn with squamous cell



carcinoma (SCC). According to the report, the majority of cutaneous tumors manifest on the ear, presenting as cutaneous horns. These lesions can be addressed through surgical intervention, specifically involving the excision of the affected ear (19). A notable report in the literature classifies this abnormality as a congenital anomaly (20), underscoring the potential for underlying genetic or developmental factors contributing to its occurrence.

Although *Cornu cutaneum* has been documented in cattle, sheep, goats, horses, cats, dogs, pigs and birds (12), there are some rare reports of its occurrence in buffalo, along with reports of its surgical management (20 - 22 ). Additionally, there are a few reports of cutaneous horns in wild animals, such as alpine chamois, which exhibit horns of varying sizes (15).

It has been observed that equine keratomas, which are conical or cylindrical growths, are a rare lesion of the horse's

foot. These lesions are derived from the epidermal cells of the coronary band and are typically located between the hoof wall and the third phalanx (23).

*Cornu cutaneum* is an uncommon neoplasm in canines. Although this lesion is typically observed in areas exposed to the sun, some case reports have documented its presence in regions with minimal sunlight exposure. This report details the case of a cutaneous horn that developed in the perianal region of a pug (24).

In felines, cutaneous horns are typically associated with feline leukemia virus-associated dermatoses (FLV) and frequently manifest in the center of the foot or paw pads (25). However, a report has emerged of a lesion exhibiting no evidence of viral infection in an atypical area of a cat's neck skin. The etiology of cutaneous horns in this case is considered to be of a congenital origin (12).



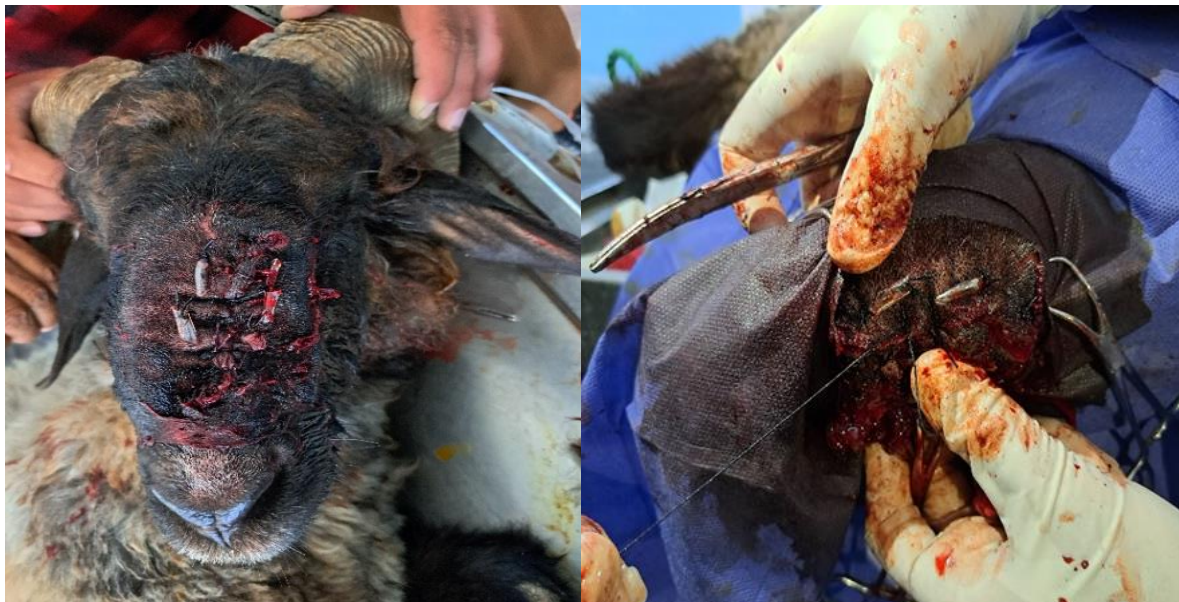

Figure 4. Skin suturing and after surgery

## Conclusion

Cutaneous horn is characterized by a cone-shaped protrusion from the skin surface, exhibiting variability in size and numerous etiologies. The primary cause of cutaneous horn remains to be elucidated, though it is predominantly associated with benign factors. In the present case, the cutaneous horn, located in the nasal region, was excised due to its fracture. This horn did not extend into the nasal cavity or sinuses and lacked a bony root. Unfortunately, further investigation is precluded by the inability to perform a histopathological examination. However, given its location and the absence of any evidence of malignancy, it is reasonable to hypothesize a relation to

sun exposure. Further investigations are recommended to ascertain the primary etiology of cutaneous horn.

## Acknowledgements

Not applicable

## Author Contributions

**Alireza Shaikhzadeh:** Surgical procedure, assisted in the clinical management of the case, writing the report draft.  
**Amin Bighan Sadegh:** Supervision, review and editing the report.

## Data Availability

Not applicable

## Ethical Approval

For this type of study, formal consent is not required.

## Conflict of Interest

The authors declare that they have no competing interests.

## Consent for Publication

Not applicable.

## Funding

The authors received no financial support for the current report.

## References

1. Mercer EH. Keratin and keratinization; an essay in molecular biology. International series of monographs on pure and applied biology, published by pergamon press, Oxford, 1961.
2. Hoefs, M., The thermoregulatory potential of Ovis horn cores. Canadian Journal of Zoology, 2000. 78(8): p. 1419-1426.
3. Li, B.-W., H.-P. Zhao, and X.-Q. Feng, Static and dynamic mechanical properties of cattle horns. Materials Science and Engineering: C, 2011. 31(2): p. 179-183.
4. Emlen, D.J., The evolution of animal weapons. Annual review of ecology, evolution, and systematics, 2008. 39(1): p. 387-413.
5. Mckittrick, J., et al., The structure, functions, and mechanical properties of keratin. Jom, 2012. 64: p. 449-468.
6. Wang, B., et al., Keratin: Structure, mechanical properties, occurrence in biological organisms, and efforts at bioinspiration. Progress in materials science, 2016. 76: p. 229-318.
7. Kitchener, A.C., Fighting and the mechanical design of horns and antlers, in Biomechanics in animal behaviour. 2021, Garland Science. p. 291-314.
8. Drake, A., et al., Horn and horn core trabecular bone of bighorn sheep rams absorbs impact energy and reduces brain cavity accelerations during high impact ramming of the skull. Acta biomaterialia, 2016. 44: p. 41-50.
9. Zhang, Y., et al., Microstructure and mechanical properties of different keratinous horns. Journal of the Royal Society Interface, 2018. 15(143): p. 20180093.
10. Carranza, J. and D. Carrasco, Cuerno cutáneo. FMC - Formación Médica Continuada en Atención Primaria, 2011. 18: p. 656-657.
11. Yu, R.C., et al., A histopathological study of 643 cutaneous horns. Br J Dermatol, 1991. 124(5): p. 449-52.
12. Igor, U., et al., A Rare case of cornu cutaneum on the skin of a cat's neck. 2021. LIV: p. 174-178.
13. Polinas, M. and G.P. Burrai, Histological and Immunohistochemical Features of Trichoblastoma in a Sarda Breed Sheep. 2020. 10(11).
14. Souza, L.N., C.R. Martins, and A.M. de Paula, Cutaneous horn occurring on the lip of a child. Int J Paediatr Dent, 2003. 13(5): p. 365-7.
15. Lorenzetti, C. and L. Corlatti, A case of exceptionally sized cutaneous horn in Alpine chamois? Journal of Mountain Ecology, 2013. 9: p. 75-82.
16. Copcu, E., N. Sivrioglu, and N. Culhaci, Cutaneous horns: are these lesions as innocent as they seem to be? World Journal of Surgical Oncology, 2004. 2(1): p. 18.
17. Phulari, R.G., et al., Cutaneous horn: A mask to underlying malignancy. J Oral Maxillofac Pathol, 2018. 22(Suppl 1): p. S87-s90.
18. Alinia, Z., et al., Cutaneous horn (cornu cutaneum) in a Pakistani goat. Comparative Clinical Pathology, 2019. 28.
19. Ladds, P.W. and P.W. Daniels, Animal model of human disease. Squamous cell carcinoma. Ovine squamous cell carcinoma. Am J Pathol, 1982. 107(1): p. 122-3.
20. Al-Ani, F.K., et al., Occurrence of congenital anomalies in Shami breed goats: 211 cases investigated in 19 herds. Small Ruminant Research, 1998. 28(3): p. 225-232.
21. Kumar, S., et al., A rare case of cornu cutaneum in Indian buffalo. Indian Journal of Veterinary Pathology, 2015. 39: p. 251.
22. Das Jagdish, Singh Rajendra, Bamniya Yatish and Kumar Pradeep (2021). Surgical management of cutaneous horn (cornu cutaneum) in a buffalo: A case report. Ruminant Science 10(1):209-210.
23. Hamir, A.N., C. Kunz, and L.H. Evans, Equine keratoma. J Vet Diagn Invest, 1992. 4(1): p. 99-100.
24. Araújo, J., S. Lima, and E. Rondon, Mucocutaneous Horn in Dog. Acta Scientiae Veterinariae, 2021. 48: p. 1-4.
25. Nagata, M. and W. Rosenkrantz, Cutaneous viral dermatoses in dogs and cats. Compend Contin Educ Vet, 2013. 35(7): p. 1- 10.